

# THYROID ULTRASOUND

Sonographer Worksheet - INTERNAL USE ONLY

For ultrasound interpretation, see radiologist's final report.



Pt Name: \_\_\_\_\_

Date: \_\_\_\_\_

History: \_\_\_\_\_

Thyroid Medication: \_\_\_\_\_

Risk Factors (circle): Previous thyroid cancer    Head/Neck Radiation    First Degree Family Hx

Previous thyroid surgery: \_\_\_\_\_

Details: \_\_\_\_\_

\_\_\_\_\_

\_\_\_\_\_

Right: \_\_\_\_\_ X \_\_\_\_\_ X \_\_\_\_\_ CM

Left: \_\_\_\_\_ X \_\_\_\_\_ X \_\_\_\_\_ CM

Diffusely Heterogeneous    Yes    No  
Vascularity    Normal    Increased    Decreased

Diffusely Heterogeneous    Yes    No  
Vascularity    Normal    Increased    Decreased

- \*Draw all nodules.
- \*Label nodules >1cm with numbers.
- \*Cine loop R and L neck Levels II-IV.

Right Nodules (in cm)

Left Nodules (in cm)

Nodule 1: \_\_\_\_\_ X \_\_\_\_\_ X \_\_\_\_\_

Nodule 1: \_\_\_\_\_ X \_\_\_\_\_ X \_\_\_\_\_

Nodule 2: \_\_\_\_\_ X \_\_\_\_\_ X \_\_\_\_\_

Nodule 2: \_\_\_\_\_ X \_\_\_\_\_ X \_\_\_\_\_

Nodule 3: \_\_\_\_\_ X \_\_\_\_\_ X \_\_\_\_\_

Nodule 3: \_\_\_\_\_ X \_\_\_\_\_ X \_\_\_\_\_

Nodule 4: \_\_\_\_\_ X \_\_\_\_\_ X \_\_\_\_\_

Nodule 4: \_\_\_\_\_ X \_\_\_\_\_ X \_\_\_\_\_



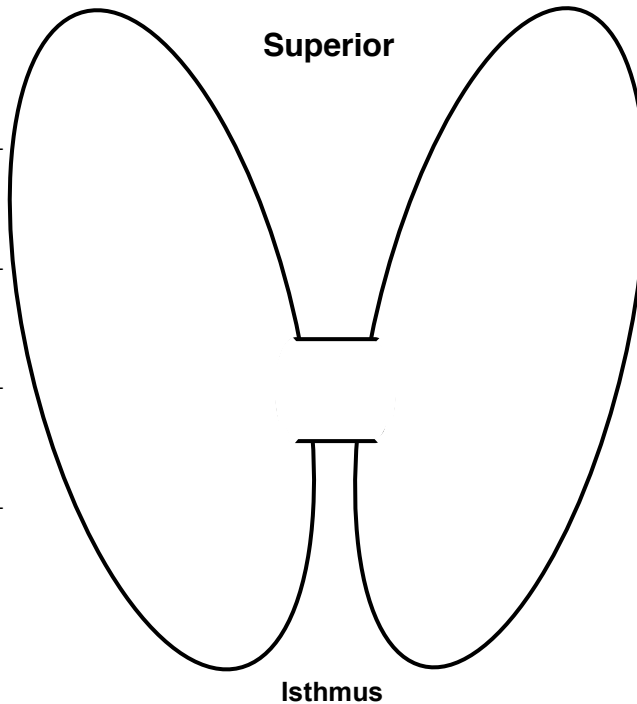

\_\_\_\_\_ cm

Comments: \_\_\_\_\_

\_\_\_\_\_

\_\_\_\_\_

\_\_\_\_\_

\_\_\_\_\_

Comments: \_\_\_\_\_

\_\_\_\_\_

\_\_\_\_\_

\_\_\_\_\_

Lymph Nodes: Normal / Abnormal

Lymph Nodes: Normal / Abnormal



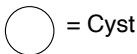

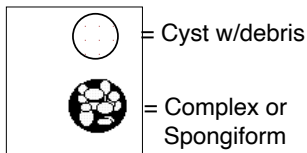

ATA 2015 Biopsy Guidelines: <https://www.liebert-pub.com/doi/pdf/10.1089/thy.2015.0020>

Sonographer: \_\_\_\_\_